

## **EU53** (MALE PELVIS CAVITY)

---



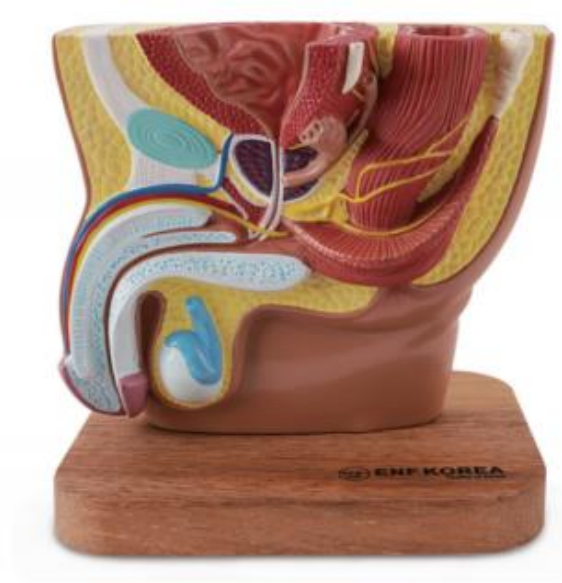

1. Bladder

2. Pubic symphysis

3. Seminal vesicles

4. vas deferens

5. Prostate

6. Rectum

7. Transverse perineal muscle

8. External anal sphincter

9. Urethra

10. Urethral bulb

11. Penis

12. Penile head

13. Testis

14. Epididymis

15. Corpus cavernosum of the penis