

## **EL21D** (*Human Skull with Colored and Painted Muscle*)

---



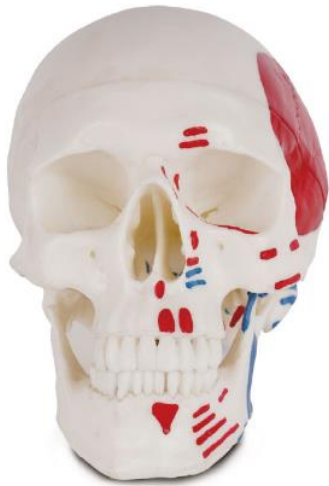

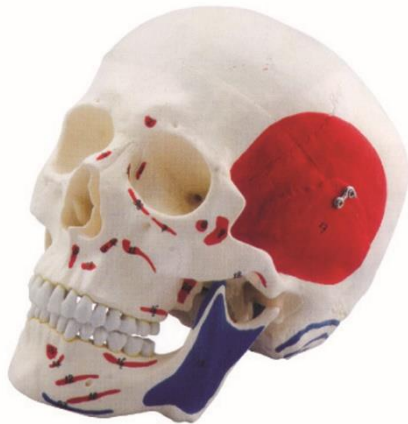

1. Frontal bone
2. Parietal bone
3. Occipital bone
4. Temporal bone
5. Ethmoid bone
6. Sphenoid bone
7. Nasal bone
8. Maxilla
9. Lacrimal bone
10. Zygomatic bone
11. Vomer
12. Inferior nasal concha
13. Palatine bone
14. Coronal suture
15. Sagittal suture
16. Lambdoid suture
17. External occipital protuberance
18. Foramen magnum
19. Occipital condyle
20. Jugular foramenMuscle
21. Carotid canal external opening
22. Styloid process
23. Mastoid process
24. Stylomastoid foramen
25. External acoustic meatus
26. Mandibular fossa
27. Articular tubercle
28. Zygomatic arch
29. Pterion
30. Supraorbital notch
31. Superior orbital fissure
32. Inferior orbital fissure
33. Optic canal
34. Fossa for lacrimal sac
35. Infraorbital fissure
36. Incisive foramina
37. Greater palatine foramen
38. Lesser palatine foramina
39. Anterior cranial fossa
40. Crista galli
41. Lesser wing of sphenoidal bone
42. Middle cranial fossa
43. Hypophysial fossa
44. Foramen rotundum
45. Foramen ovale
46. Foramen spinosum
47. Foramen lacerum
48. Posterior cranial fossa
49. Internal acoustic opening
50. Hypoglossal canal
51. Mandible
52. Coronoid process

## **EL21D** (*Human Skull with Colored and Painted Muscle*)

---

**53. Condylar process**

**54. Mental foramen**

**55. Mandibular foramen**

**A1. Depressor Supercilii**

**A2. Orbicularis Oculi Muscle -Upper  
Orbital Part**

**A3. Orbicularis Oculi Muscle  
-Palpebral Part**

**A4. Orbicularis Oculi Muscle -Lacrimal  
Part**

**A5. Orbicularis Oculi Muscle -Lower  
Orbital Part**

**A6. Procerus Muscle**

**A7. Levator Labii Superioris Alaeque  
Nasi Muscle**

**A8. Levator Labii Superioris Muscle**

**A9. Transverse Part of Nasalis Muscle**

**A10. Nasalis Muscle-Alar Part**

**A11. Levator Anguli Oris Muscle**

**A12. Depressor Septic Nasi Muscle**

**A13. Incisive Muscle of Upper Lip**

**A14. Buccinator Muscle**

**A15. Zygomaticus Minor Muscle**

**A16. Zygomaticus Major Muscle**

**A17. Masseter Muscle**

**A18. Temporalis Muscle**

**A19. Platysma**

**A20. Occipitalis Muscle**

**A21. Sternocleidomastoid Muscle**

**A22. Splenius Capitis Muscle**

**A23. Longissimus Capitis Muscle**

**A24. Posterior Belly of Digastric  
Muscle**

**A25. Trapezius Muscle**

**A26. Semispinalis Capitis Muscle**

**A27. Obliquus Capitis Superior  
Muscle**

**A28. Rectus Capitis Posterior Major  
Muscle**

**A29. Rectus Capitis Posterior Minor  
Muscle**

**A30. Rectus Capitis Lateralis Muscle**

**A31. Stylopharyngeus Muscle**

**A32. Stylohyoid Muscle**

**A33. Styloglossus Muscle**

**A34. Levator Veli Palatini Muscle**

**A35. Tensor Veli Palatini Muscle**

**A36. Rectus Capitis Anterior Muscle**

**A37. Longus Capitis Muscle**

**A38. Superior Constrictor Muscle**

**A39. Medial Pterygoid Muscle**

**A40. Lateral Pterygoid Muscle**

**A41. Incisive Muscle of Lower Lip**

**A42. Mentalis Muscle**

**A43. Depressor Labii Inferioris Muscle**

**A44. Depressor Anguli Oris Muscle**

**A45. Anterior Belly of Digastric  
Muscle**

**A46. Geniohyoid Muscle**

**A47. Genioglossus Muscle**

**A48. Mylohyoid Muscle**