# MUSCLES OF THE HUMAN ARM (7 PARTS – LIFE SIZE)

---



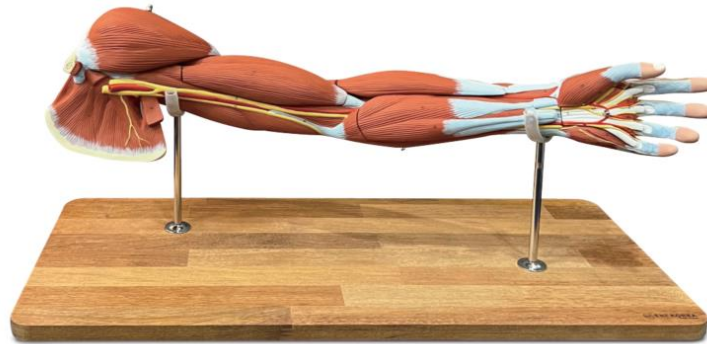

1. Clavicle
2. Scapula
3. Spine of Scapula
4. Acromion
5. Coracoid process
6. Susscapularis
7. Subclavius
8. Latissimus dorsi
9. Pectoralis minor
10. Supraspinatus
11. Infraspinatus
12. Teres minor
13. Teres major
14. Deltoid
15. Humerus
16. Biceps brachii

- 16a. Long head
- 16b. Short head
17. Coracobrachialis
18. Brachialis
19. Brachial artery
20. Median nerve
21. Ulnar nerve
22. Triceps brachii
- 22a. Medial head
- 22b. Long head
- 22c. Short head
23. Olecranon
24. Radial nerve
25. Deep brachial artery
26. Medial brachial intermuscular septum

27. Brachioradialis
28. Pronator teres
29. Flexor carpi radialis
30. Palmaris longus
31. Flexor carpi ulnaris
32. Flexor superficialis
33. Flexor pollicis longus
34. Flexor digitorum profundus
35. Pronator quadratus
36. Radial artery
37. Ulnar artery
38. Common interosseous artery
39. Anterior interosseous artery

40. Anterior interosseous nerve
41. Superficial palmar branch
42. Extensor carpi radialis longus
43. Extensor carpi radialis brevis
44. Extensor digitorum
45. Extensor digiti minimi
46. Extensor carpi ulnaris
47. Anconeus
48. Supinator
49. Abductor pollicis longus
50. Extensor pollicis brevis
51. Extensor pollicis longus
52. Extensor indicis

# **MUSCLES OF THE HUMAN ARM** (7 PARTS – LIFE SIZE)

---

- 53. Ulnar
- 54. Radius
- 55. Recurrent  
interosseous artery
- 56. Posterior  
interosseous artery
- 57. Posterior interosseous n.
- 58. Abductor pollicis brevis
- 59. Flexor pollicis brevis
- 60. Tendon of flexor digitorum  
superficialis
- 61. Lumbricales
- 62. Flexor digiti minimi brevis
- 63. Abductor digiti minimi
- 64. Superficial palmar arch
- 65. Deep palmar branch
- 66. Deep palmar arch
- 67. Common palmar digital  
artery
- 68. Proper palmar digital  
artery
- 69. Common palmar digital  
nerve
- 70. Proper palmar digital  
artery
- 71. Adductor pollicis
- 72. Palmar interossei
- 73. Palmar metacarpal artery
- 74. Metacarpal bone
- 75. Tendon of extensor  
digitorum
- 76. Dorsal aponeurosis of the  
finger
- 77. Dorsal metacarpal artery
- 78. Dorsal digital artery